

Cutter guide. 4mm Curved corners. Size: 86mm(w) x 55mm(h)



PRE-HOSPITAL



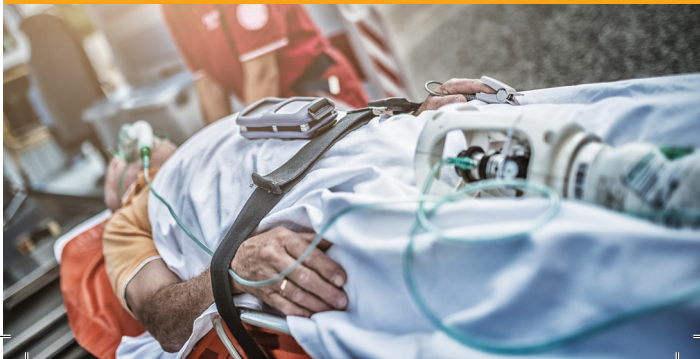

PRE-HOSPITAL

1. Diagnose stroke
2. Choose hospital
3. Emergency transport
4. Pre-notify team



HYPERACUTE



HYPERACUTE

1. Prenotification
2. Direct to CT
3. Point of care tests
4. Treat at CT



CT IMAGING



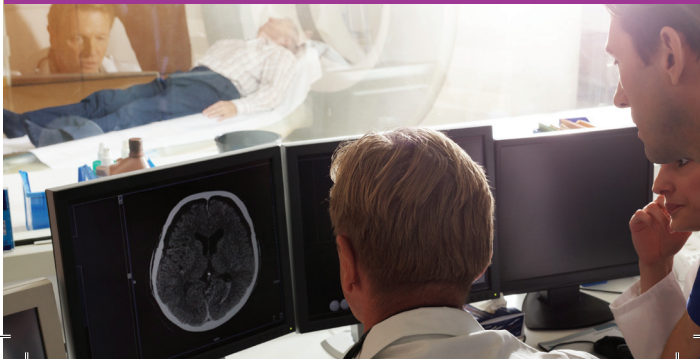

CT IMAGING

1. No evidence of bleeding
2. Severity (e.g. $<1/3$ MCA)

Signs of early ischaemic damage

1. Hyperdense artery sign
2. Internal capsule
3. Basal ganglia sign
4. Insular ribbon sign
5. Swelling (Sulci/Midline)



DECISION MAKING



DECISION MAKING

1. Diagnosis
2. Bleed/No Bleed
3. Severity
4. Contraindications



POST ACUTE



POST ACUTE

1. Fever
2. Sugar
3. Swallowing

